































| AREAS VIEWED by 12 LEAD ECG | |
|--------------------------------|--|
| AVR AVL, I | |
| V1, V2 | |
| | |
| V3, V4 | |
| V5, V6 | |
| II, III, AVF | |

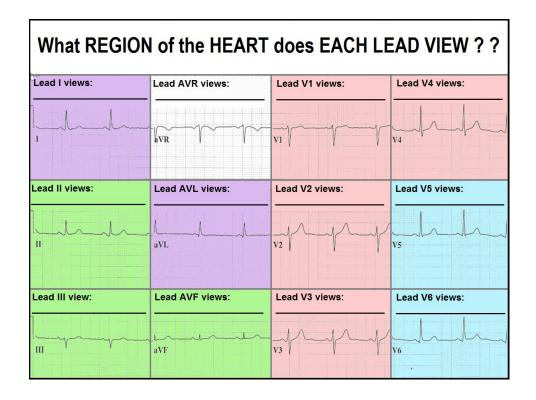



The INDICATION for obtaining a POSTERIOR LEAD ECG is:

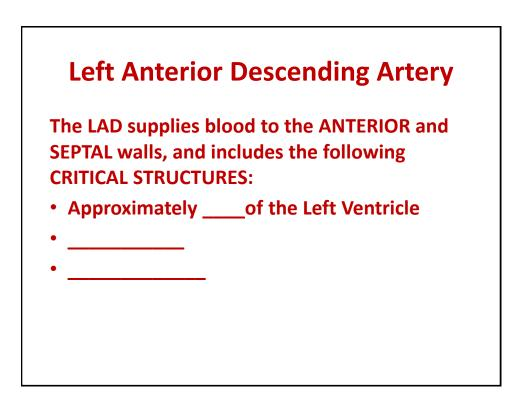

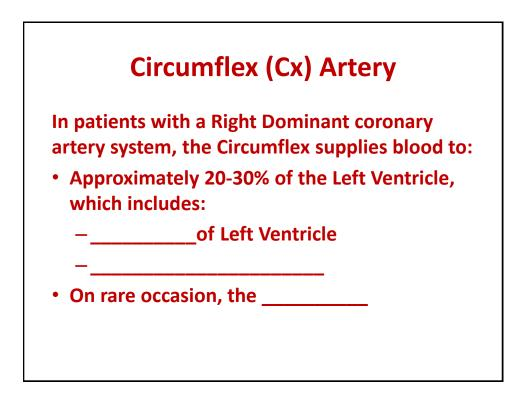

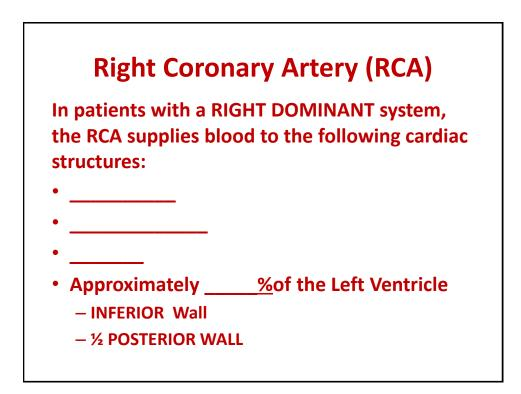

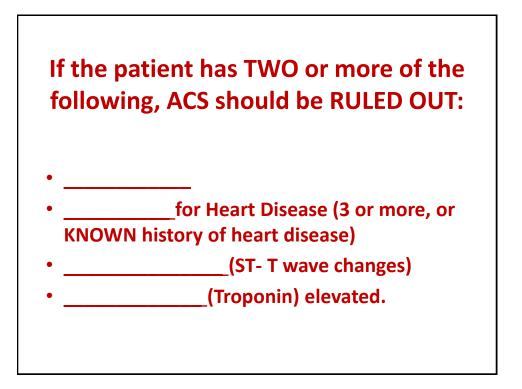

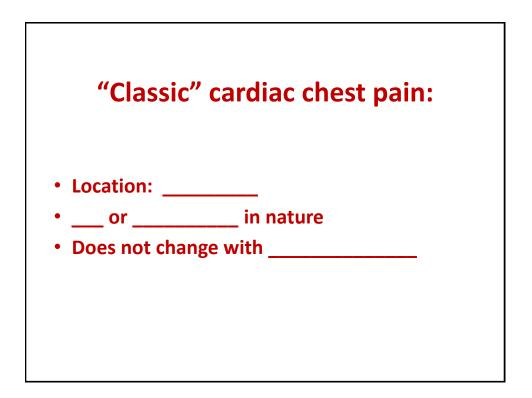

All patients with ACS symptoms . . .

STAT 12 Lead ECG; obtain and have read within ______!!! ACC/AHA Guideline!

ECG Indicators of ABNORMAL PERFUSION (possible ischemia / infarction) in Patients with Normal Width QRS Complexes (QRS duration < 120 ms)

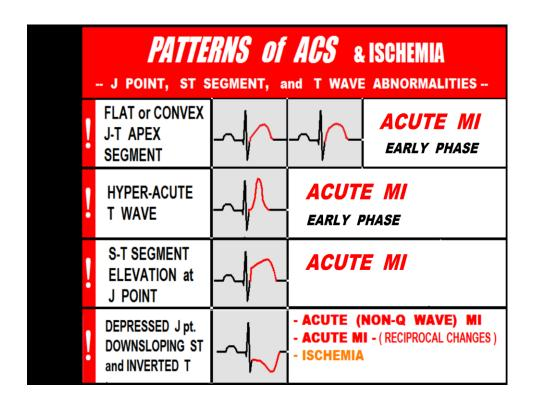

| INVERTED T WAVE | $\sim \sim$ | - MYOCARDITIS - Electrolyte Imbal. - Ischemia | |
|-------------------------------------------|-------------|--------------------------------------------------------|--|
| SHARP S-T T ANGLE | ~~ | - ACUTE MI (NOT COMMON) - ISCHEMIA | |
| BI-PHASIC T WAVE (WELLEN'S) | $\sim h$ | - SUB-TOTAL LAD LESION - Vasospasm - Hypertrophy | |
| DEPRESSED J POINT with UPSLOPING ST | ~~ | - ISCHEMIA | |
| DOWNSLOPING S-T SEGMENT | ~~ | - ISCHEMIA | |
| | | | |







